

Internal Jugular Vein Trombosis as an Initial Presentation of Signet-Ring Cell Adenocarcinoma of Unknown Origin

Gediz Murat Serin^{a, c}, Abdullah Soydan Mahmutoglu^b, Şenol Polat^c,
Elif Aksoy^d, Hasan Tanyeri^c

Abstract

Internal jugular vein (IJV) thrombosis is a rare entity. Cases of IJV thrombosis associated with malignancy have been reported. Signet-ring cell adenocarcinoma is a unique subtype of mucin-producing adenocarcinoma that usually develops in the gastrointestinal tract. We report signet-ring cell adenocarcinoma (SRCAC) presented initially with an IJV thrombosis prior to the discovery of the neoplasm.

Keywords: Internal jugular vein; Thrombosis; Signet-ring cell adenocarcinoma

Introduction

Internal jugular vein (IJV) thrombosis is a rare entity. Drug abuse, trauma and venous catheterization are the most common causes of IJV thrombosis [1, 2]. IJV thrombosis is less commonly seen secondary to malignancies, infection, hypercoagulopathy conditions, functional neck dissections and ovarian hyperstimulation syndrome [2-5]. It may also occur spontaneously.

We describe signet-ring cell adenocarcinoma (SRCAC) presented initially with an IJV thrombosis.

Case Report

A 41-year-old man attended to an emergency unit with neck pain, nausea and fatigue and discharged after non-specific treatment. The following day, he fainted at an international airport after a three hours flight. He was taken to the nearest hospital and discharged again on the same day without any specific diagnosis. The next day, he attended to our otolaryngology department with the same complaints. Due to the neck pain and the history of faint, ultrasonography of the neck was performed. Ultrasonography revealed left IJV thrombosis. The patient was hospitalized and immediately heparinized using low molecular weight heparine. Routine blood tests were done and they were within normal limits. Neck, thorax and abdominal computed tomography (CT) and neck, thorax CT angiography were performed. CT angiography showed thrombosis of the left jugular vein including to the subclavian vein (Fig. 1a, b). The abdominal CT



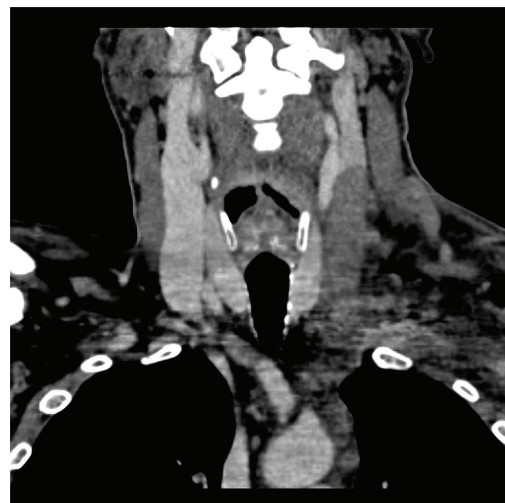

Figure 1 (a, b). CT angiography showed thrombosis of the left jugular vein.

Manuscript accepted for publication May 26, 2011

^aAcıbadem Health Care Group, Bakırköy Hospital, Department of Otorhinolaryngology, Istanbul, Turkey

^bBaskent University Istanbul Hospital, Department of Radiology, Istanbul, Turkey

^cAcıbadem University, Medical Faculty, Department of Otorhinolaryngology, Istanbul, Turkey

^dAcıbadem Health Care Group, Maslak Hospital, Department of Otorhinolaryngology, Istanbul, Turkey

^eCorresponding author: Acıbadem Health Care Group, Bakırköy Hospital, Department of Otorhinolaryngology, Halit Ziya Uşaklıgil Cad. No:1, Bakırköy 34140 Istanbul, Turkey.

Email: gedizserin@yahoo.com

doi:10.4021/jmc225w



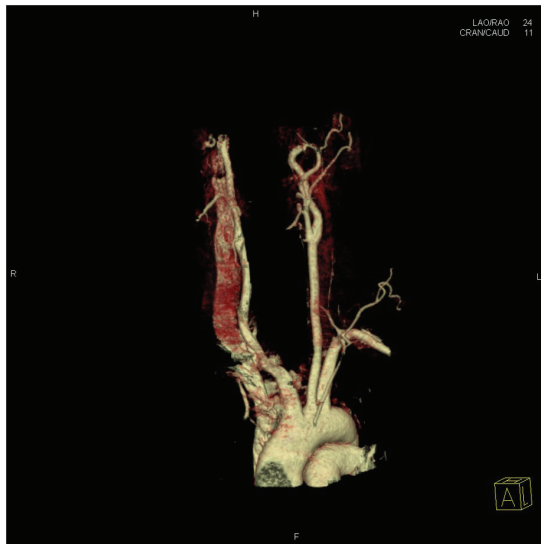

showed perigastric, mesenteric and retroperitoneal paraaortic multiple enlarged lymph nodes. No abnormalities of the gastrointestinal tract were identified on imaging or endoscopy. Laparoscopic evaluation of the intraabdominal lymph nodes was performed. Histopathological findings showed metastasis of SRCAC. With the diagnosis of SRCAC metastasis of unknown origin, the patient underwent appropriate chemotherapeutic treatment and he died eight months after the initial diagnosis.

Discussion

The diagnosis of IJV thrombosis can be overlooked. Clinical manifestations such as neck pain with or without a tender swelling in the neck can be misleading. Without a particular previous history of some predisposing factors of IJV thrombosis, such as drug abuse, venous catheterization or trauma, a clinician has to be suspicious to diagnose IJV thrombosis.

SRCAC is a unique subtype of mucin-producing adenocarcinoma that usually develops in the gastrointestinal tract. However, it is infrequently seen in other organs such as the lung, thyroid and prostate. In general, the prognosis is poor for patients with adenocarcinoma of unknown primary, and it is difficult to select the optimal type of chemotherapy [6-8].

Several cases of IJV thrombosis associated with malignancy have been also reported [3]. This case illustrated an unusual presentation of a rare condition. After several diagnostic tests, and eliminating the other probable causes we came to the conclusion that the cause of IJV thrombosis was malignancy according to histopathological findings of abdominal lymph nodes. Malignant neoplasms can be as-

sociated with IJV thrombosis through two mechanisms. This may occur from a primary or metastatic local tumor mass obstructing the jugular blood flow by compression to result in stasis and thrombosis or even direct invasion into the vein. In our case, ultrasonography revealed multiple lymph nodes around the IJV showing no sign of compression to the vein. This appearance could also result from a migratory thrombophlebitis known to occur in association with various malignancies [9]. The pathophysiology is postulated to be a hypercoagulable state related to elevated levels of factor VIII and accelerated production of thromboplastin [10].

Lieberman et al. reported the correlation between thrombophlebitis and cancer in a group of 81 patients [9]. Thrombophlebitis was recognized prior to the discovery of the neoplasm in 60% of the patients. Metastatic adenocarcinoma induces a migratory thrombophlebitis secondary to the hypercoagulable state of cancer. Therefore, thrombophlebitis may be the first indication that an occult neoplasm is present [9, 10].

This case demonstrated an unusual presentation of a rare condition. Every patient with thrombophlebitis must undergo a careful history, a complete physical examination, and a thorough investigation to avoid misdiagnosis of an occult malignancy. Clinicians should be alert of such pathology in similar patients, in order to ensure early investigations and treatment of primary disease.

References

1. Cohen JP, Persky MS, Reede DL. Internal jugular vein thrombosis. *Laryngoscope*. 1985;95(12):1478-1482.
2. Chowdhury K, Bloom J, Black MJ, al-Noury K. Spontaneous and nonspontaneous internal jugular vein thrombosis. *Head Neck*. 1990;12(2):168-173.
3. Pata YS, Unal M, Gulhan S. Internal jugular vein thrombosis due to distant malignancies: two case reports and literature review. *J Laryngol Otol*. 2008;122(3):318-320.
4. De Sena S, Rosenfeld DL, Santos S, Keller I. Jugular thrombophlebitis complicating bacterial pharyngitis (Lemierre's syndrome). *Pediatr Radiol*. 1996;26(2):141-144.
5. Martinelli I, Cattaneo M, Panzeri D, Taioli E, Mannucci PM. Risk factors for deep venous thrombosis of the upper extremities. *Ann Intern Med*. 1997;126(9):707-711.
6. Akamatsu S, Takahashi A, Ito M, Ogura K. Primary signet-ring cell carcinoma of the urinary bladder. *Urology*. 2010;75(3):615-618.
7. Sakai Y, Kanomata N, Itami H, Kajimoto K, Sakuma T, Ohbayashi C. Signet-ring cell carcinoma of the stomach metastasizing to renal cell carcinoma: a case report and review of the literature. *Kobe J Med Sci*. 2010;55(6):E122-131.
8. Veit JA, Reichelt U, Tesche S. Signet ring cell adeno-

- carcinoma of the oropharynx: presentation of a rare case and review of the literature. *Auris Nasus Larynx*. 2009;36(6):717-720.
9. Lieberman JS, Borrero J, Urdaneta E, Wright IS. Thrombophlebitis and cancer. *JAMA*. 1961;177(542-545).
 10. Amundsen MA, Spittell JA, Jr., Thompson JH, Jr., Owen CA, Jr. Hypercoagulability associated with malignant disease and with the postoperative state. Evidence for elevated levels of antihemophilic globulin. *Ann Intern Med*. 1963;58(608-616).